Vol. 42 | No. 2 | **MAY - AUGUST 2021** | pp 67-77

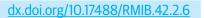



E-LOCATION ID: 1136

Detection of Exudates and Microaneurysms in the Retina by Segmentation in Fundus Images

Detección de Exudados y Microaneurismas en la Retina por Segmentación en Imágenes de Fondo

E. Bernal-Catalán¹, E. De la Cruz-Gámez¹, J. A. Montero-Valverde¹, R. Hernández Reyna¹, J. L. Hernandez-Hernández² ¹Tecnológico Nacional de México/Instituto Tecnológico de Acapulco ²Tecnológico Nacional de México/Instituto Tecnológico de Chilpancingo

ABSTRACT

This article proposes two methodologies for the detection of lesions in the retina, which may indicate the presence of diabetic retinopathy (DR). Through the use of digital image processing techniques, it is possible to isolate the pixels that correspond to a lesion of RD, to achieve segmenting microaneurysms, the edges of the objects contained in the image are highlighted in order to detect the contours of the objects to select by size those that meet an area of 15 to 25 pixels in the case of 512x512 images and identify the objects as possible microaneurysms, while for the detection of exudates the green channel is selected to contrast the luminous objects in the retinography and from the conversion to gray scale, a histogram is graphed to identify the ideal threshold for the segmentation of the pixels that belong to the exudates at the end of the optical disk previously identified by a specialist. A confusion matrix supervised by an ophthalmologist was created to quantify the results obtained by the two methodologies, obtaining a specificity of 0.94 and a sensitivity of 0.97, values that are outstanding to proceed with the classification stage.

KEYWORDS: Diabetic Retinopathy; Exudates; Microaneurysms; Image Processing; Segmentation

REVISTA MEXICANA DE INGENIERÍA BIOMÉDICA | Vol. 42 | No. 2 | MAY - AUGUST 2021

RESUMEN

Este artículo propone dos metodologías para la detección de lesiones en la retina, que pueden significar la presencia de retinopatía diabética (RD). Mediante el uso de técnicas de procesamiento de imágenes digitales se logra aislar los pixeles que corresponden a una lesión propia de RD, para lograr segmentar microaneurismas se resaltan los bordes de los objetos contenido en la imagen con la finalidad de detectar los contornos de los objetos para seleccionar por tamaño los que cumplan con un área de 15 a 25 pixeles en el caso de imágenes de 512x512 y se identifiquen los objetos como posibles microaneurismas, mientras que para la detección de exudados se selecciona el canal verde para contrastar los objetos luminosos en la retinografía y a partir de la conversión a escala de grises se grafica un histograma para identificar el umbral idóneo para la segmentación de los pixeles que pertenecen a los exudados al final eliminar el disco óptico previamente identificado por un especialista. Se creó una matriz de confusión supervisada por un oftalmólogo para cuantificar los resultados obtenidos por las dos metodologías obteniendo una especificidad del 0.94 y una sensibilidad del 0.97, unos valores que son sobresalientes para proceder con la etapa de clasificación.

PALABRAS CLAVE: Retinopatía Diabética; Exudados; Microaneurismas, Procesamiento de imágenes; Segmentación

Corresponding author

TO: Eduardo Bernal Catalán INSTITUTION: Tecnológico Nacional de México/Instituto Tecnológico de Acapulco ADDRESS: Sauces #13, Col. Universal, C. P. 40188, Zumpango del Río, Guerrero, México E-MAIL: MG18320003@acapulco.tecnm.mx Received: 13 November 2020 Accepted: 1 March 2021

INTRODUCTION

The analysis of medical images is a recurring process in the medical branch in order to obtain correct results on the detection and location of objects that determine a diagnosis or the course of a treatment to monitor changes obtained by medical methods depending on the disease, the success of a diagnosis depends significantly on the ability of a professional to visualize the object of study.

In the methodology of an artificial vision system, the segmentation stage is carried out in order to locate the objects of interest to determine the existence of any disease or results of surgery or treatment. The digital images obtained from the photographs taken to the fundus of the eye (Retinographies) give the opportunity to search for lesions that obstruct the patient's vision that leads to total loss of sight or even to be able to observe the results of a treatment applied to prevent the damage from expanding and see the positive results of medication or any surgical intervention.

Diabetes mellitus is a major health problem worldwide that is estimated to reach 592 million in 2035 ^[1]. In different specialized magazines, DR is the most frequent complication of long-term diabetes mellitus ^[2].

In the "Encuesta Nacional de Enfermedades Crónicas" (ENEC) or The National Survey of Chronic Diseases (NSCD) reports that, in Mexico, diabetes mellitus has been identified as a serious public health problem with alarming numbers that rank from 12 to 14 million people with this disease, of which it stands out that approximately 40% suffer from retinopathy ^[3].

DR is the third leading cause of irreversible blindness in Mexico and is presented as the main disease in people of productive age between 14 and 64 years in developing countries. The patients with Diabetes Mellitus, 10% have visual limitation and 2% suffer from total and irreversible blindness ^[4]. This visual complication is becoming more and more frequent among the young population and that brings with it the increase in cases of disability pensions, due to the partial or total loss of the sense of sight that results in a significant economic expense. See figure 1.

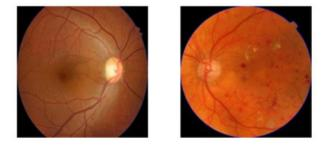

FIGURE 1. Healthy retina and retina with diabetic retinopathy.

The lesions that occur with DR vary in size and color; this is a relevant feature that allows classifying one from the other. The present work covers the most common types of lesions that allow early detection of DR: Exudates and Microaneurysms. See figure 2.

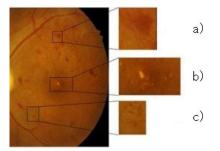

FIGURE 2. Diabetic Retinopathy Lesions. a) Hemorrhage, b) Exudate and c) Microaneurysm.

Computer-aided programs exist for the detection of glaucoma, macular degeneration, and the detection of retinopathy of prematurity; however, the main screening application focuses on the early detection of diabetic retinopathy.

Computer-aided diagnosis is one of the most common and essential tools today, where medical images play an important role in the creation of image processing techniques. Usman M. Akram^[5] developed a proposal to detect dark and bright lesions within a retinography, taking these two as the main descriptors of the objects of interest.

As an antecedent, the method proposed by Balazs Harangi and Andras Hajdu^[6] is taken into consideration, which creates an algorithm divided into 3 stages, which are the extraction of candidates, precise segmentation of contours and labeling of candidates with true or false values, which is based on grayscale morphology that allows to identify the bright regions and then extract the precise limit of the objects presenting a method based on active contours to increase the precision of the segmentation. Then, a regional classifier is applied to eliminate false positives considering the characteristics based on regions and thus obtain the appropriate descriptors to train a Naive-Bayes classifier with which they obtained a sensitivity of 0.92, a specificity of 0.68 and an accuracy of 0.82.

Microaneurysms are a lesion to which several investigations have been assigned for the automatic detection of these, researchers from the University of Guadalajara in conjunction with researchers from the merida technology ^[7] developed a methodology based on the creation of masks that allowed to separate and identify the objects of a digital retinography and using the area size descriptor according to the number of pixels of each object.

There are segmentation algorithms ^[8] in order to identify objects that are not part of the disease, such as blood vessels, since they are present in all retinographies in order to eliminate objects that do not represent an injury to the eye, a semi-automatic method developed to measure and quantify the geometric and topological properties of vascular trees in which 3 stages are proposed: thinning, branching and crossing, where the insertion points are identified to segment the union between them, labelling and storing a code chain. This method recognizes areas and angles, obtaining geometric data and connectivity information.

There are computer-assisted diagnostic systems such as RISA ^[9] that, using the morphology of the vascular tree, allow the detection of veins and arteries, allowing the rest of the scene to be isolated and separated, leaving only foreign objects on the retina. It is a scalable system that can be nourished by this type of research and more robust methods. RISA transforms a retinography into a binary image, obtaining the objects of interest to obtain information from their characteristics using morphological changes of the images.

The objective of this type of methodologies is to generate the necessary information to carry out training of learning algorithms, if the quality of segmentation and certainty are high, better results are obtained during training.

MATERIALS AND METHODS

The data set used for the experimentation of the two proposed methodologies is MESSIDOR, which is a database established to facilitate studies on the computer-assisted diagnosis of diabetic retinopathy. The database contains 1200 color images obtained by ophthalmology departments using a non-mydriatic TRC NW6 ophthalmoscope with a 45-degree field of view, of which 800 photographs were taken of patients with dilated pupils and 400 without dilatation. The images were captured using 8 bits per color and with the following sizes: 1440x960 pixels, 2240x1488 pixels and 2304x1536 pixels ^[10]. Derived from the variation in sizes, a standard resize is applied to 512x512 to avoid variations in the results.

A methodology is proposed for the detection and extraction of shiny lesions that signify the presence of exudates in the retina, due to the color and intensity of brightness, these objects can be highlighted over the others to achieve an extraction of the objects in question, the proposed methodology includes by 3 stages: Preprocessing, Exudate extraction and Elimination of false positives (FP).

a) Preprocessing

Because the retina does not have any type of internal illumination, the little or no illumination can be uniform and with a low contrast, which is why preprocessing is used to highlight and contrast the objects that exist in the scene ^[11].

The image preprocessing consists of three steps on the original image, in a specific order to enhance the objects and give more probability of success to the next phase, the steps are: Elimination of noise, Extraction of the green channel and Conversion to scale of gray.

Noise is an effect that appears in all existing digital images, it is the random appearance of signals captured by an acquisition device, which do not belong to the original scene [12]. It is a very noticeable effect in the images that are taken in places with low luminosity, such as the back of the eye. For this case, the Gaussian smoothing filter was chosen since it is the most effective in eliminating noise in medical images due to the noise inherently generated by the capture sensor due to the low level of illumination and its own temperature, and even more. due to the circuits of the devices that cause their own noise of the electronic circuit and to blur the image in such a way that the gradient of the shiny objects is more uniform and thus distinguish from their soft edge to their hard shape. The Gaussian filter is a low-pass filter whose coefficients are assigned by the Gaussian distribution function ^[13].

Figure 3 shows the transformation that results when applying the Gaussian filter to an image.

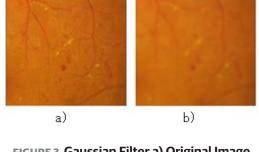

FIGURE 3. Gaussian Filter a) Original Image b) Noise Elimination.

One element that serves as a powerful descriptor is color, which greatly simplifies the task of detecting and extracting objects from any scene. The colors that exist in the taking of a scene are the combination of the primary colors Red, Green and Blue in different intensities to cover the great variety of colors of the RGB Model.

With the opinion of Konstantinos Rapantzikos ^[14], for this methodology it was selected to choose the green channel (G for RGB) because it enhances and contrasts the shiny objects over the image background, facilitating the segmentation of the objects of interest more effectively.

Computer programs use a simple method of converting a color image to grayscale. An addition of the three RGB channels is made to obtain a single shade of gray taking different percentages of intensity of each one, for Red use 30%, Green 59% and Blue 11%, which, according to expert studies, this it is the closest way in which the human eye captures the intensity of light according to its color ^[15].

The function for the conversion to grayscale from the RGB color model is a mathematical expression that is applied to each one of the pixels of the image to obtain a new gray palette with different ranges of clarity. The equation 1, is as follows:

$$Y = R * 0.3 + G * 0.59 + B * 0.11 \tag{1}$$

Finally, the result of the preprocessing is shown in Figure 4, with each of its steps so that the details of the shiny objects are highlighted and the stage of obtaining characteristics can be advanced.

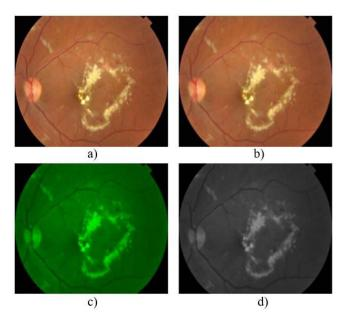

FIGURE 4. Preprocessing Steps. a) Original image, b) Noise removal, c) Green channel extraction, d) Grayscale conversion.

b) Extraction of exudates

In this second stage, the processes that lead to the identification of the shiny objects that are of interest are proposed, for this, two steps are used, which are Calculation of the histogram and Binarization to obtain all the potential candidates for shiny lesions (Exudates).

Histograms are one of the most important techniques applied for representation and management of information in a digital image and is relevant for the enhancement or segmentation tasks. There is a wide variety of software that performs this function and due to its low consumption of resources and speed it has made it essential in real-time processing tasks ^[16].

The group of biomedical engineers from the University of Valladolid ^[17] propose the use of the histogram to identify exudates in retinographies after normalizing the image to a gray scale where the exudates are transformed into objects with high gray intensities, using the average quantity of 200 pixels to identify lesions with greater intensity, the disadvantage of a fixed value is that they depend on external lighting and the ophthalmoscope focus may not perceive exudates that are captured with little lighting detail, even ignoring those that are find a recent appearance on the retina.

The resulting statistics from the histogram calculation is a graph with two axes (horizontal and vertical) in which the horizontal axis represents the gray levels that can be found in a left grayscale image where the darkest value is black at right where the maximum value is white. The rest of the clarity levels are uniformly distributed according to the number of pixels that contain the same level of gray and that set of pixels of the same tone corresponds to some object in the image.

In Figure 5 the graph that results from the grayscale image obtained in the preprocessing stage is shown in which a range of pixels that tend more to a light color is chosen because the lesions we are looking for are bright and clear.

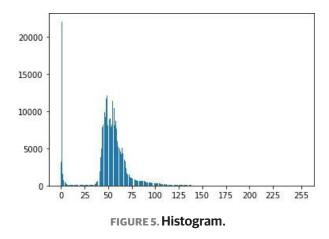

Binarization is one of the most basic techniques of segmentation ^[18] with which the background of an image and the different objects that constitute it are divided. Binarization selects the pixels that have a

specific value that is interpreted from the histogram calculation and thus be able to identify the objects in the image according to their brightness.

c) Elimination of false positives

Due to the similarity of brightness intensity between the exudates and the optic disc (OD), it can become confusing at the time of binarization, therefore, after performing the feature extraction stage, the OD is previously removed identified. In figure 6 the result of the extraction step is observed, and the elimination of false positives is carried out.



FIGURE 6. Elimination of false positives. a) Binarization, b) Elimination of OD.

Hard and soft exudates were uniformly detected, looking for the particularity of being shiny objects and thus facilitating their detection. In Figure 7 are shown examples of original retinographies, detection of exudates in binary image and the superposition of the images as a sample of the results obtained.

The proposed methodology for the detection and extraction of microaneurysm lesions by means of digital retinographies has three stages to carry out the detection of the objects that interest us: Preprocessing, Microaneurysm extraction and Elimination of FP.

a) Preprocessing

Due to the contrast and great variety of red tones in the images, this stage is of great importance to be able to carry out the detection of microaneurysms and discuss.

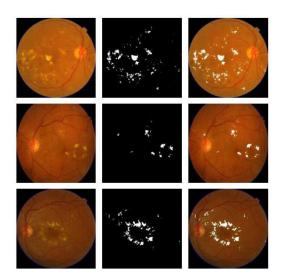

FIGURE 7. Detection of exudates.

The LAB color model ^[19] is a system that measures the three colors of RGB light in the context of specific lighting, combining lighting, color and reflective surface. Each LAB acronym includes a spatial axis in which L is light in a range from white to black, A occupies the colors between green and red, and B for the colors that are between blue and yellow ^[20].

After obtaining the Luminosity channel of the LAB model, an inverse or negative operator is applied that creates an inverse image from the LAB input image, being of great help in the medical field since it optimally contrasts inconspicuous objects. The transformation function is given by equation 2.

$$(i,j) = 255 - (i,) \tag{2}$$

A median filter is applied to the resulting image to remove noise. Finally, an enhanced edge enhancement is made to highlight the changes in image intensities and to be able to detect the location of the lesions more accurately. In Figure 8 the result of each step and end of the preprocessing stage is shown.

The detection of microaneurysms has been studied for a long time since it is the main lesion that, if detected in time, would allow a rapid medical response to start with the pertinent treatment that can prevent vision loss. Various articles develop different types of methods for their localization, some use mathematical morphology ^[21] ^[22], some others opt for an analysis based on the characteristics of the lesions ^[17] ^[24] size, perimeter, intensity, etc. And other methods based on eigenvalues.

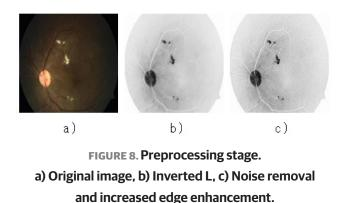

The purpose of these steps is to normalize the contrast of the image to have a greater range of success in the detection of microaneurysms, a suggestion pro-

b) Extraction of microaneurysm

posed by Alan D. Fleming^[23].

Based on the method proposed by J. H. Hipwell ^[24], the elimination of background variations is of great importance to highlight the characteristics of small round objects and classify them based on their size and intensity.

After applying an increased edge enhancement in the preprocessing stage, it is helpful at the beginning of the extraction stage as applying the Canny edge detection algorithm greatly improves the detection of the contours of objects of interest in the field.

The next process consists of filling in the identified contours and subtracting the image resulting from the Canny algorithm to eliminate the edges, leaving only a binary image with the detected lesions as shown in Figure 9.

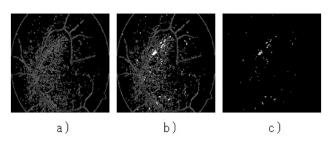

FIGURE 9. Object extraction. a) Edge detection, b) Contour fill, b) Lesions detected.

c) Elimination of false positives

The similarity of shapes between lesions can cause the detection of objects that are not microaneurysms, even the OD can become confused and appear in the final binary image to eliminate FP of this type, a function is carried out that detects the size in pixels of the detected objects, in this case retinographies of a size of 512x512 were used and the established value was no greater than 20 and the objects of greater size are eliminated.

In some cases, it was possible to identify hard exudates that coincided with the size and shape of the microaneurysms, for the elimination of these FP the first mentioned methodology was applied and with the two final images of the methodologies a subtraction of the exudates was applied to the resulting from the microaneurysms that eliminated the shiny lesions.



FIGURE 10. Results of the methodology. a) Detected objects, b) Elimination of false positives

d) Microaneurysm detection results

The detection of microaneurysms was based on the shape of the objects, locating their edges by changing the intensities of the gray levels. The algorithm was conceived for automatic execution, speeding up the obtaining of results from several images in a reduced time. Through the support of a specialist ophthalmologist, he verified the result of the methodology and resolved a general precision value of 0.92, number that was obtained from the division of the correct detections and the total of images processed.

In Figure 11 the result is shown, compared to the original image.

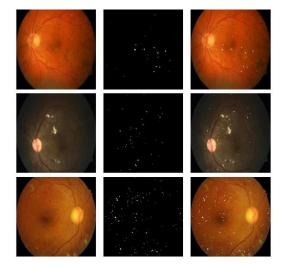

FIGURE 11. Detection of microaneurysms.

RESULTS AND DISCUSSION

For the evaluation of both lesion segmentation methodologies, a confusion matrix is made as shown in Table 1, to calculate the specificity and sensitivity of said detection algorithms and thus verify their efficacy against healthy and diseased retinographies.

True Positives (TP): It is the type of result that indicates when the algorithm has detected a lesion in a retinography where it is known that the lesion exists.

False Positives (FP): It is the type of result that indicates when the algorithm has detected a lesion in a retinography where it is known that the lesion does not exist.

True Negatives (TN): It is the type of result that indicates when the algorithm has not detected a lesion in a retinography in which it is known that there is no lesion.

False Negatives (FN): It is the type of result that indicates when the algorithm has not detected any lesion in a retinography in which it is known that there is any injury.

	~ ~	-	
TADIE 1	(onti	ICIOD	matriv
TABLE 1.	COLLE	ISIUIT	

	WITH LESION	NO LESIÓN	TOTAL
POSITIVE DETECTION	TP = 237	FP = 12	249
NEGATIVE DETECTION	FN = 6	TN = 189	195
TOTAL	243	201	444

Specificity indicates the efficiency of the algorithm to detect cases that are negative, and its formula is as follows:

$$E = \frac{TN}{TN + FP}$$

Interpreting the specificity formula with the data from the confusion matrix we obtain that E= 189/(189+12) gives a result of **0.94**.

To calculate the sensitivity to obtain the efficiency of the algorithms when correctly detecting the lesions as positive, the formula is the following:

$$S = \frac{TP}{TP + FN}$$

Where applying the results of the confusion matrix gives us the operation of S = 237/(237+6), and we obtain a sensitivity level of **0.975**.

CONCLUSIONS

This article proposes two methodologies for the arrest of two types of lesions in the fundus of the eye from retinographies taken by an ophthalmoscope at low cost, making use of free use technologies. These processes, divided into 3 stages, are part of the development of an artificial vision system for the early detection of diabetic retinopathy to support ophthalmologists for the primary detection of the disease and to be able to treat and prevent loss of sight.

The principle of each methodology consists of enhancing the details and characteristics of the objects of interest from a first pre-processing stage to facilitate the extraction of lesions and eliminate false positives and perform the correct segmentation of the lesions.

For the detection of exudates, one of the main steps was the choice of the green channel of the RGB color model that enhances the bright objects in the scene to facilitate the localization of lesions using the data provided by the histogram and thus find the ideal threshold to terminate the binarized and segmented image. On the other hand, in the methodology for the detection of microaneurysms, the enhancement of the image edges in the preprocessing stage and its smoothing was prioritized to improve the efficiency of the Canny edge detection algorithm, which serves as the main detector of lesions and then apply the filling of the detected contours that results in the microaneurysms.

The running time of the microaneurysm detection algorithm is 0.1050486540000085 seconds per image of a size of 512x512 on a computer with a 7th generation Intel Core i7 processor, with 16 GB of RAM and solid-state disk for higher speed of writing, while the exudate algorithm was not measured because the threshold in each image varies and an average value does not give the desired results when generated automatically and they are processed individually to obtain optimal results. Although the techniques used in both methodologies are basic, they have shown good results and a low consumption of resources, being able to execute them on computers with basic characteristics.

The results of both methodologies demonstrate a better performance than that of previously published research ^[6] ^[7] comparing specificity and sensitivity, taking specificity as the most important value when checking the efficiency of the algorithm, being able to quantify the capacity to correctly identify negative cases. Other objects that can be found in the retina such as blood vessels, optic disc, macula, and haemorrhages must be detected to proceed to the training stage to classify them by normal and abnormal objects and be successful in the stage of classification that several authors recommend the creation of a vector support machine. This article is part of a series of documents published on each stage of development of a complete machine vision system.

AUTHOR CONTRIBUTIONS

E.B.C. contributed to the development and programming of the algorithms for the proposed methodologies. E.C.G. contributed to obtain quantitative results (sensitivity and specificity) of the used methodologies. J.A.M.V. analyzed the image processing algorithm. R.H.R. developed a state-of-the-art bibliographical search. J.L.H.H. contributed to processing image analysis.

ACKNOWLEDGMENTS

Authors are grateful to the National Technological Institute of Mexico/Technological Institute of Acapulco, for supporting this work.

CONFLICTS OF INTEREST

The authors declare no conflicts of interest. The funders had no role in the design of the study; in the collection, analyses, or interpretation of data; in the writing of the manuscript, or in the decision to publish the results.

REFERENCES

- Basto-Abreu A, Barrientos-Gutiérrez T, Rojas Martínez R, et al. Prevalencia de diabetes y descontrol glucémico en México: resultados de la Ensanut 2016. Salud Publica Mex [Internet]. 2020;62(1):50-59. Available from: https://doi.org/10.21149/10752
- Martínez Rubio M, Moya Moya M, Bellot Bernabé A, et al. Cribado de retinopatía diabética y teleoftalmología. Arch Soc Esp Oftalmol [Internet]. 2012;87(12):392-395. Available from: http://dx.doi.org/10.1016/j.oftal.2012.04.004
- [3] Instituto Nacional de Salud Pública. Encuesta Nacional de Salud y Nutrición de Medio Camino 2016 [Internet]. Secretaria de Salud; 2016. Available from: https://ensanut.insp.mx/encuestas/ ensanut2016/informes.php
- [4] Federación Mexicana de Diabetes A. C. Retinopatía diabética [Internet]. Federación Mexicana de Diabetes A. C; 2017. Available: http://fmdiabetes.org/retinopatia-diabetica-estadisticas
- [5] Akram UM, Khan SA. Automated Detection of Dark and Bright Lesions in Retinal Images for Early Detection of Diabetic Retinopathy. J Med Syst [Internet]. 2012;36(5):3151-3162. Available from: <u>https://doi.org/10.1007/s10916-011-9802-2</u>
- [6] Harangi B, Hajdu A. Automatic exudate detection by fusing multiple active contours and regionwise classification. Comput Biol Med [Internet]. 2014;54(1):156-171. Available from: https://doi.org/10.1016/j.compbiomed.2014.09.001
- [7] Norma RH, Janet MP, Miguel MU, et al. Detección de microaneurismas en la retina. XXXVIII Congreso Nacional de Ingeniería Biomédica. Ingeniería Biomédica. Mazatlán: SOMIB; 2015;92-95.
- [8] Martinez-Perez ME, Highes AD, Stanton, AV, et al. Retinal vascular tree morphology: A Semi-Automatic Quantification. IEEE Trans Biomed Eng [Internet]. 2002;49(8):912-917. Available from: https://doi.org/10.1109/tbme.2002.800789
- [9] Gelman R, Martínez Pérez ME, Vanderveen DK, et al. Diagnosis of Plus Disease in Retinopathy of Prematurity Using Retinal Image multiScale Analysis. Investig Ophthalmol Vis Sci [Internet].
 2005;46(12):4734-4738. Available from: https://doi.org/10.1167/iovs.05-0646
- [10] Decencière E, Zhang X, Cazuguel G, et al. FEEDBACK ON A PUBLICLY DISTRIBUTED IMAGE DATABASE: THE MESSIDOR DATABASE. Image Anal Stereol [Internet]. 2014;33(3):231-234. Available from: https://doi.org/10.5566/ias.1155
- [11] Uribe Valencia LJ. Detección automática de exudados en imágenes a color del fondo del ojo para el pre-diagnóstico de la retinopatía diabética [master's thesis]. [Tonantzintla]: Instituto Nacional de Astrofísica, Óptica y Electrónica, 2014. 99p. Spanish.
- [12] Flores Mamani O. Sistema de diagnóstico de la retinopatía diabética mediante imágenes digitales [dissertation]. [Ciudad de la Paz]: Universidad Mayor de San Andrés, 2014. 108p. Spanish.
- [13] Vivanco LMQ, Sánchez FH, Marañón DCE. Optimización de los filtros mediana-gaussiano para una mejor convergencia del snake en la segmentación de imágenes médicas. In: XV Convención y Feria Internacional Informática 2013 - I Congreso Integracionista de las Ciencias y las Tecnologías Informáticas. La Habana: Ministerio de Informática y Comunicaciones; 2013. Spanish.

- [14] Rapantzikos K, Zervakis M, Balas, K. Detection and segmentation of drusen deposits on human retina: Potential in the diagnosis of age-related macular degeneration. Med Image Anal [Internet]. 2003;7(1):95-108. Available from: https://doi.org/10.1016/s1361-8415(02)00093-2
- [15] Flores Eraña JG. Síntesis digital de color utilizando tonos de gris [master's thesis]. [San Luis Potosí]: Universidad Autónoma de San Luis Potosí, 2009. 49p. Spanish.
- [16] Sepulveda Giraldo A. Procesamiento de imágenes por medio de filtros acusto-ópticos [master's thesis]. [Pereira]: Universidad Tecnológica de Pereira, 2007. 80p.
- [17] García M, Sánchez, CI, Poza J, et al. Detection of Hard Exudates in Retinal Images Using a Radial Basis Function Classifier. Ann Biomed Eng [Internet]. 2009;37(7):1448-1463. Available from: https://doi.org/10.1007/s10439-009-9707-0
- [18] La Serna Palomino S, Román Concha UN. Técnicas de segmentación en procesamiento digital de imágenes. RISI [Internet]. 2009;6(2):9-16. Available from: https:// revistasinvestigacion.unmsm.edu.pe/index.php/sistem/article/ view/3299
- [19] Schwarz MW, Cowan WB, Beatty JC. An experimental comparison of RGB, YIQ, LAB, HSV, and opponent color models. ACM Trans Graph [Internet]. 1987;6(2):123-158. Available from: https://doi.org/10.1145/31336.31338
- [20] Mokrzycki WS, Tatol M. Perceptual difference in Lab Colour space as the base for object colour identification. In: Burduk R, Kurzynski M, Wozniak M, Zolnierek A (eds). Computer Recognition Systems 4 [Internet]. Berlin: Springer-Verlag Berlin Heidelberg; 2009. Available from: https://doi.org/10.13140/2.1.3650.5927
- [21] Wisaeng K, Sa-Ngiamvibool W. Exudates Detection Using Morphology Mean Shift Algorithm in Retinal Images. IEEE Access [Internet]. 2019;7:11946-11958. Available from: https://doi.org/10.1109/ACCESS.2018.2890426
- [22] Akter, M, Uddin MS, Khan MH. Morphology-Based Exudates Detection from Color Fundus Images in Diabetic Retinopathy. In 2014 International Conference on Electrical Engineering and Information & Communication Technology [Internet]. Dhaka: IEEE; 2014:1-4. Available from: https://doi.org/10.1109/ICEEICT.2014.6919124
- Fleming AD, Philip S, Goatman KA, et al. Automated microaneurysm detection using local contrast normalization and local vessel detection. IEEE Trans Med Imag [Internet].
 2006;25(9):1223-1232. Available from: https://doi.org/10.1109/TMI.2006.879953
- Hipwell JH, Strachan F, Olson JA, et al. Automated detection of microaneurysms in digital red-free photographs: a diabetic retinopathy screening tool. Diabet Med [Internet]. 2000;17(8):588-594. Available from: https://doi.org/10.1046/j.1464-5491.2000.00338.x